

NEW BEAUTY®

THE BEAUTY AUTHORITY

SUMMER-FALL 2018

**Elle
MACPHERSON**
at 54

THE GLIS IS E

HOLLYWOOD'S FAVORITE
**SECRET
SURGERY**

RADIANT skin SHINY hair

INSIDE:
 + The Newest Lunchtime Laser
 Head-to-Toe Vampire Facials
 Summer's Best New Serums
 Amazing Makeovers

THE CLINIC
 GALLERY



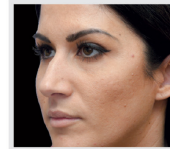

BEFORE



AFTER

A rhinoplasty performed by New York facial plastic surgeon Jennifer M. Levine, MD gave this 36-year-old patient a narrower nose and a more refined tip, which streamlined her facial profile.



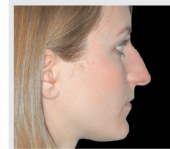

BEFORE

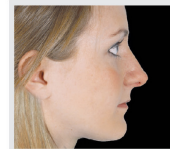

AFTER

This 21-year-old patient sought San Francisco facial plastic surgeon David W. Kim, MD for a rhinoplasty to correct a severe nasal obstruction and improve the appearance of her nose.



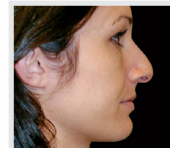

BEFORE

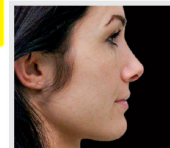

AFTER

Unhappy with the overprojection of her dorsal hump and hanging nasal tip, this 28-year-old patient sought Lake Oswego, OR facial plastic surgeon Mark A. Petroff, MD for a rhinoplasty.



BEFORE



AFTER

This 23-year-old patient did not like the shape of her nasal tip. She sought Los Angeles facial plastic surgeon Kian Karimi, MD for an open rhinoplasty to take down the bump on her nasal bridge and elevate the tip.



BEFORE



AFTER

Tampa, FL facial plastic surgeon Dean Davis, MD performed a rhinoplasty on this 47-year-old patient to take down the bump on her nasal bridge and fix the deviated septum that made her nose appear crooked.



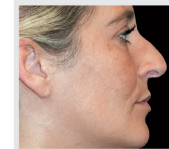

BEFORE



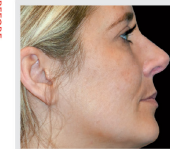

AFTER

Princeton, NJ plastic surgeon Adam Hamawy, MD performed a rhinoplasty to bring down the hump on this 34-year-old patient's nasal bridge, which straightened her nose to give her the shape she desired.



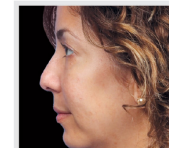

BEFORE



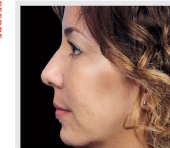

AFTER

Using Restylane Lyft to perform a nonsurgical rhinoplasty, Scottsdale, AZ facial plastic surgeon James Bouzoukis, MD lifted the drooping tip on this 47-year-old patient's nose.



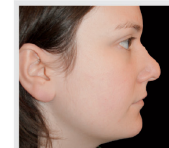

BEFORE



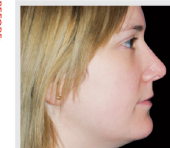

AFTER

New York facial plastic surgeon Lee Ann M. Klausner, MD performed a revision rhinoplasty on this 25-year-old patient's nasal bridge to reduce the bump and fix her breathing issues.